



Preoperative Evaluation of Sesamoid Position in Patients with Hallux Valgus Deformity via Diagnostic Ultrasound: A Feasibility Study



John Marshall, BA; Lowell Weil, Jr., DPM, MBA, FACFAS; Erin Klein, DPM, MS, FACFAS; Robert Joseph, DPM, PhD, FACFAS; Adam Fleischer, DPM, MPH, FACFAS

Dr. William M. Scholl College of Podiatric Medicine at Rosalind Franklin University of Medicine and Science, North Chicago, IL

Introduction and Methodology

- Hallux abducto valgus (HAV), or "bunion", is one of the most common deformities of the foot and ankle with prevalence of 23% in groups aged 18-65 y/o and 36% in groups over the age of 65 y/o.
- Basic components of the deformity consistent of first metatarsal varus (medial deviation), hallux valgus (lateral deviation), and sesamoid displacement/subluxation. Per Kim et al., 87% involve 1st metatarsal pronation and 72% involve sesamoid subluxation.
- Our initial goal was to establish a protocol utilizing ultrasound (US) to quickly, easily, and accurately image the 1st MTPJ and sesamoid apparatus that can differentiate a true sesamoid subluxation (when lateral release is warranted) from a pseudosubluxation preoperatively (when lateral release may actually be harmful).
- Protocol:
- US of 1st MTP in NP
- US of 1st MTP in maximal DF*
- US of 1st MTP in maximal PF
- 15 30 sec dynamic video clip of 1st MTP ROM*
- Sesamoid position was assessed in relation to the 1st metatarsal head and crista.
- This position was then compared to the sesamoids on preoperative radiographs and positions were determined utilizing Hardy and Clapham's method.

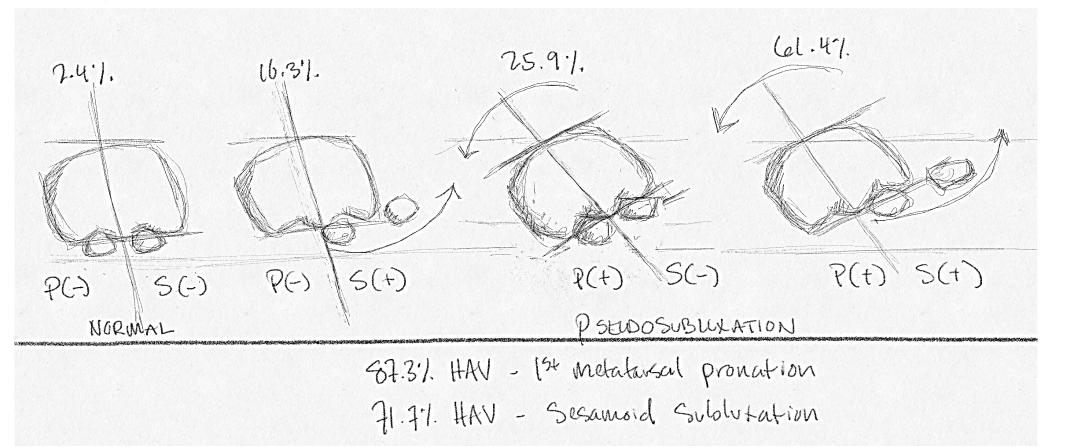

Procedure

- During preoperative visit patients who agreed to take part in the study and were scheduled for corrective HAV at the Weil Foot and Ankle Institute underwent sonographic imaging of the 1st MTPJ (Sonosite M-Turbo, 18 MHz).
- Sesamoid position was determined in real-time using US and later qualitatively compared to preoperative radiographs (AP and axial sesamoid)

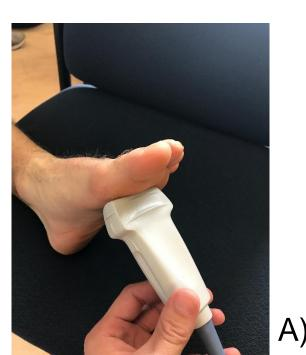

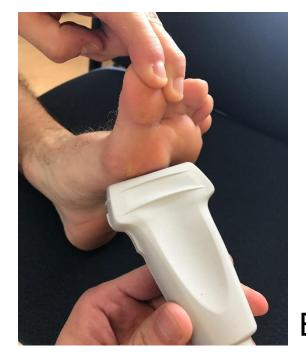

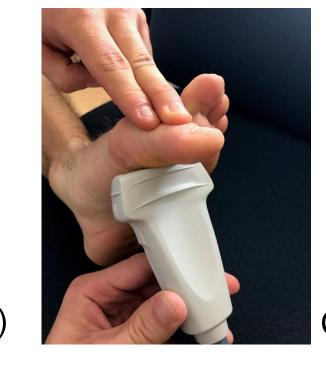

A) 1st MTPJ Neutral position
B) 1st MTPJ in maximal dorsiflexion
C) 1st MTP in maximal plantarflexion

Results

- Total of 10 patients were evaluated, with 8 participants having corresponding imaging data available for comparison.
- The WB AP radiographs showed an equal to or greater severity of potential sesamoid subluxation than US and/or SA images.

Patient #	US sesamoid position	AP sesamoid position	SA sesamoid position
1	3	4	~3-4
2	R: 2, L: 1-2	R: 3-4, L: 2	R: 2-3, L: 1-2
3	4	4	4
4	R: 4-5, L: 3	R: 5, L: 4	R: 4-5, L: 3
5	2	3	2-3
6	1	2	N/A
7	2	3	N/A
8	3	5	N/A

Anterior – Posterior (AP) Radiographs

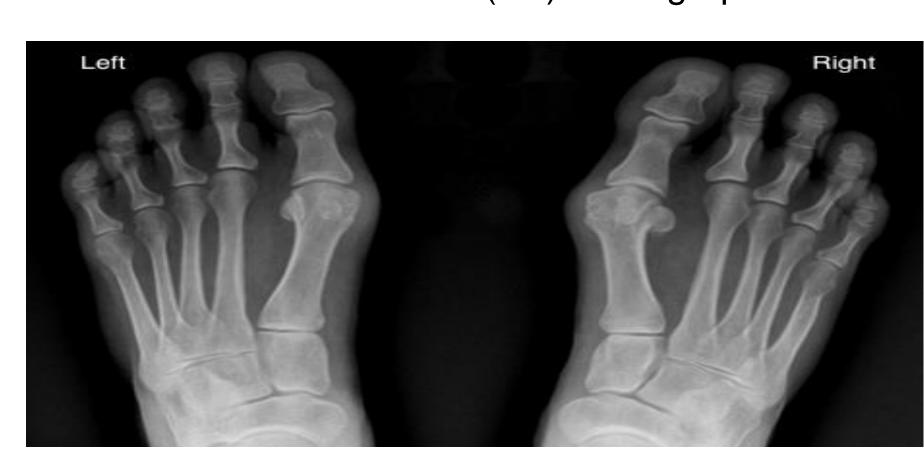

Ultrasound (US) images

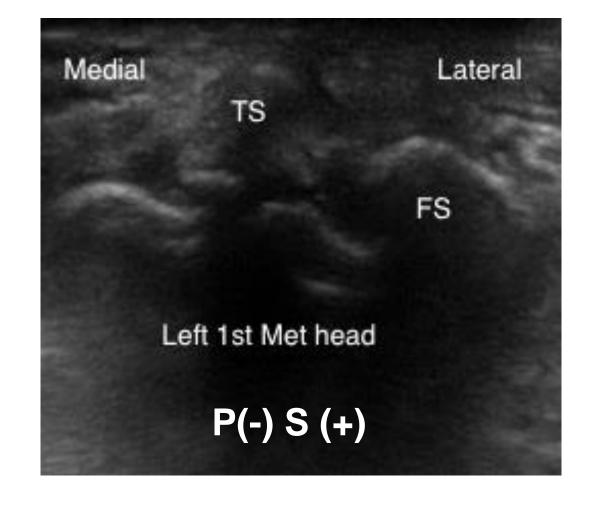

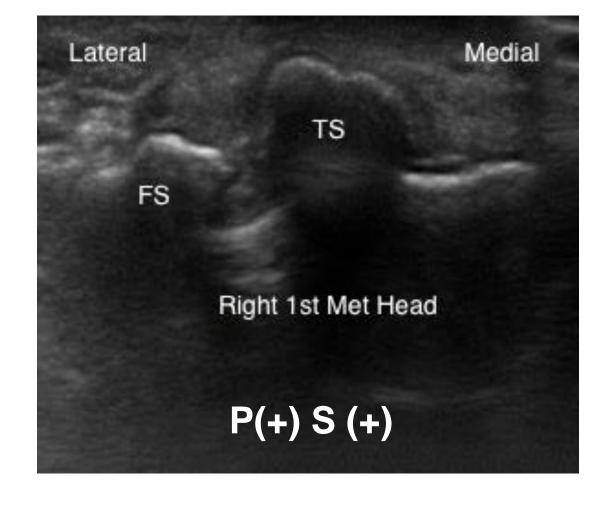

Sesamoid Axial (SA) Radiographs

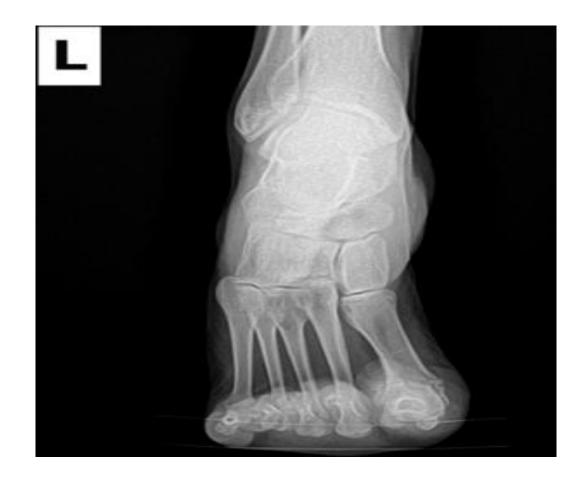

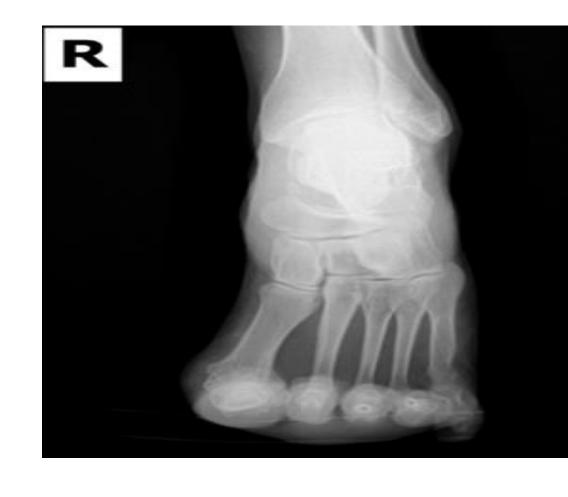

Discussion

- An accurate understanding of sesamoid position and axial rotation of the 1st metatarsal is very important in the preoperative assessment of the HAV patient.
- According to Kim et al. approximately 28% of HAV patient's do not show sesamoid subluxation, and thus in a quarter of HAV patients lateral sesamoid release might be contraindicated and may cause more harm than good.
- With some studies showing up to 78% recurrence rates and up to 25% patient dissatisfaction post HAV correction, proper procedure selection including when to add a lateral soft tissue release needs to be more fully understood.
- In this preliminary work, we developed a protocol using US that was quick (avg. time was less than 3 min.) and accurate for differentiating true subluxation from a pseudosubluxation.
- Future work will want to:
 - Add a larger number of participants with varying foot-types.
 - Further evaluation of the US data include metatarsal pronation angle analysis.
 - Add reliability testing for our new technique for experienced and inexperienced raters (i.e., reliability between and within raters).
 - Compare our ultrasound grading system to intra-operative sesamoid inspection and axial sesamoid radiographs.

References

metatarsal arthrodesis for hallux abducto valgus: a case series and critical review of the literature. J Foot Ankle Surg 2013;52(3):348-354

2. Mashima N, Yamamoto H, Tsuboi I, et al. Correction of hallux valgus deformity using the center of rotation of angulation method. J Orth Sci 2009;14(4):377-384

3. Paley D, Herzenberg JE, eds. *Principles of Deformity Correction*. Springer-Velag, Berlin, 2005

4. Scranton PE Jr, Rutkowski R. Anatomic variations in the first ray- part 1: anatomic aspects related to bunion surgery. Clin Orthop Relat Res 1980;(151):244-255.

5. Mizuno S, Sima Y, Yamaxaki K. Detorsion osteotomy of the first metatarsal bone in hallux valgus. J Jpn Orthop Assoc 1956;30:813-819.

6. Okuda R, Yasuda T, Jotoku T, Shima H. Proximal abduction-supination osteotomy of the first metatarsal for adolescent hallux valgus: a preliminary report. J Orthop Sci 2013;18(3):419-425

7. Dayton P, Kauwe M, DiDomenico L, Feilmeier M. Quantitative Analysis of the Degree of Frontal Rotation Required to Anatomically Align the First Metatarsal Phalangeal Joint During Modified Tarsal-Metatarsal Arthrodesis Without Capsular Balancing J Foot Ankle Surg 2016;55(2):220-235

9. Mortier JP, Bernard JL, Maestro M. Axial rotation of the first metatarsal head in a normal population and hallux valgus patients. Orthop Traumatol Surg Res 2012;98(6):677-683.

10. Catanese D, Popowitz D, DPM, Gladstein A.Measuring Sesamoid Position in Hallux Valgus. When Is the Sesamoid Axial View Necessary? Foot & Ankle Specialist 2014: 7(6): 457-

8. Hardy RH, Clapham JCR. Observations on hallux valgus. J Bone Joint Surg 1951;33(3):376-391

11. Talbot KD, Saltzman CL. Assessing sesamoid subluxation: how good is the AP radiograph? Foot Ankle Int 1998;19(8):547-554

12. Dayton P, Feilmeier M, Hirschi J, et al. Observed changes in radiographic measurements of the first ray after frontal plane rotation of the first metatarsal in a cadaveric foot model. Foot Ankle Surg 2014;53(3):274-278

13. Kim Y, Kim JS, Young KW, et al, A New Measure of Tibial Sesamoid Position in Hallux Valgus in Relation to the Coronal Rotation of the First Metatarsal in CT Scans Foot & Ankle International 2015, Vol. 36(8) 944–952

14. Symeonidi P, Zikoudis D. Ultrasound-guided injections in the treatment of stress fractures of the hallucal sesamoids. AOFAS 2015.

15. Nix S, Smith M, Vicenzino B. Prevalence of hallux valgus in the general population: a systematic review and meta-analysis. Journal of Foot and Ankle Research 2010, 3:21

Acknowledgments

 This work was partially funded by a grant (2T35DK074390) from the National Institute of Diabetes and Digestive and Kidney Diseases (NIDDK). NIDDK had no role in the study design, data collection or analysis.