

Minimally Invasive Inter-metatarsal Nerve Decompression for Morton's Neuroma, a Review of 27 Cases Andy F. Archuleta, MPH, Jeanne Darbinian, MPH, Tenaya A. West, DPM, Miranda L. Ritterman Weintraub, PhD, MPH, Jason D. Pollard, DPM FACFAS

Background

- Few studies have assessed minimally invasive nerve decompression (MIND) to treat Morton's Neuroma (MN).
- Prior studies have assessed patient satisfaction rather than complication rates or need for additional surgery. In addition these studies have not considered patients demographic and clinical characteristics that may aid in determining the optimal surgical approach.

Statement of Purpose

- Retrospective case series to evaluate the effectiveness of MIND to treat MN.
- Patient postoperative satisfaction and complication rates including the need for open neurectomy were assessed.
- Patient demographic and clinical characteristics were recorded.

Literature Review

- The reported incidence of MN is 50.2/100,000 cases for men and 87.8/100,000 cases for women (1).
- Non-operative management is often utilized as the first line of treatment with varying rates of success.
- Footwear modification has an efficacy of 41% (2).
- The efficacies of corticosteroid injection is 51%, sclerosing alcohol injection is 71%, and radiofrequency ablation is 81% and 59% of patients who undergo surgery fail at least 3-12 months of conservative treatment prior to surgery (3).
- Complication rates occur in up to 25% of surgically treated cases with greatest concern for stump neuroma formation in 6-14% of patients (2-4).

Materials & Methods

- Study Cohort: Patients who underwent a MIND to treat a painful MN within a Kaiser Permanente Northern California (KPNC) facility between January 2008 and December 2017 and did not undergo any additional procedures at time of surgery (n=25 patients included).
- Clinical Diagnosis: Based on clinical exam, history of present illness, results of previous diagnostic injections and pain upon palpation of the involved inter-metatarsal (IM) space. Presence of a Mulder's click preoperatively was recorded. Standard radiographs were reviewed to rule out possible osseous pathology which could contribute to the symptoms.
- Postoperative Complications: Surgical site infections, wound healing complications, digital deformities, post-neuritic pain or the need for an open neurectomy following MIND.
- Clinical and Demographic Data: Duration of symptoms from initial presentation to surgery, body mass index (BMI), smoking status, race/ ethnicity, history of previous corticosteroid or sclerosing injections.

Kaiser Permanente Oakland

Materials & Methods, continued

- Postoperative satisfaction: Patient responses to a series of questions. Satisfaction levels recorded as:
- 1. Excellent: No subjective pain, restriction with shoe gear, and/or vigorous activity.
- 2. Good: If pain was mild or there was occasional discomfort, or there was some restriction in shoe gear or mild restriction with vigorous activity. 3. Fair: If pain was moderate or consistent, or there was restriction with most shoe gear and/or activities.
- 4. Poor: If there was a need for an open neurectomy, additional treatments with corticosteroid injections for recalcitrant MN symptoms were required, there was a postoperative digital deformity, or the patient reported a poor level of satisfaction.

Figure: Surgical Steps for Minimally Invasive inter-metatarsal Nerve Decompression Step 2 Step 3 Step 4 Step 1 Step 5

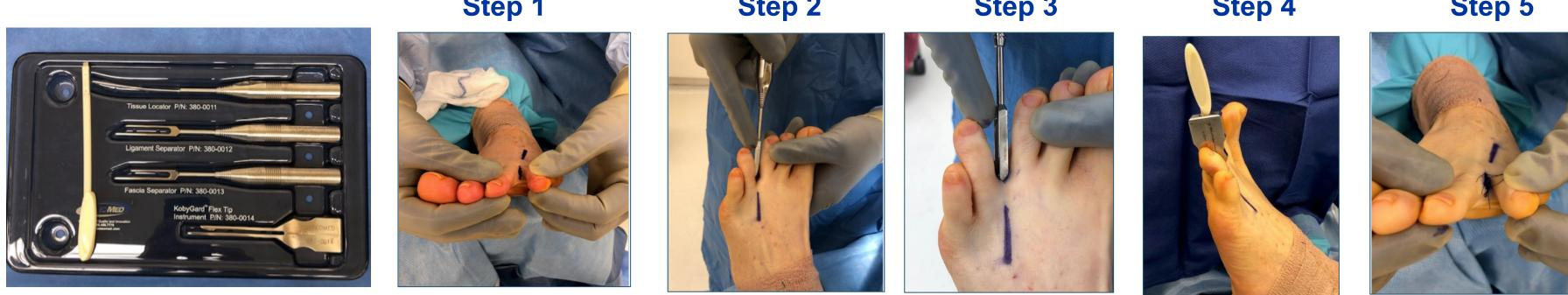

Results

Patient satisfaction	Age (years)	# CS* injections	Mulder's click	IM † :
Excellent				
	76	3	Yes	3 rd
	56	1	Yes	2 nd
	57	1	No	3 rd
	68	1	Unknown	2 nd
	65	1	No	3 rd
	54	0	No	3 rd
	51	1	Yes	3 rd
	56	2	Yes	3 rd
	49	1	No	3 rd
	46	3	Yes	3 rd
	45	2	No	3 rd
Good				
	46	3	Yes	3 rd
	62	1	Yes	3 rd
Poor				
	56	2	Yes	3 rd
	53	1	Yes	3 rd
	31	2	Yes	3 rd
	29	0	Yes	3 rd
	48	1	Unknown	3 rd
	74	3	Yes	3 rd
	57	1	Yes	3 rd
	56	2	Yes	3 rd
	50	2	Yes	3 rd
Not disclosed				
	58	1	Yes	3 rd
	53	2	Yes	3 rd
	41	2	Yes	3 rd
	58	1	No	3 rd
	62	1	Yes	3 rd



y patient satisfaction (n=27 cases) space Complications

None	No
None	No
Dehiscence	No
None	No
None	No
Continued painful MN	Yes
Dehiscence, Continued painful MN	Yes
Continued painful MN	Yes
Continued painful MN	Yes
Continued painful MN	Yes
Continued painful MN	No
Dehiscence	No
None	No
Continued painful MN	No
Dehiscence	No
None	No

Open neurectomy

- 7731(17)30065-6.
- 1976:69:853

- unknown.



Results, continued

• 27 MINDs were performed on 25 patients (2 performed bilaterally). • 19 (76%) were female; mean age at time of surgery was 54.2 ± 11.1 (range 29-76) years; mean BMI of 26.6 kg/m² ± 5.5 (range 20.8-42.4). The mean duration of symptoms from presentation to MIND was 14.9 ± 12.1 (range 2.4 to 43.7) months.

• 25 cases (93%) performed to the 3rd IM space; 2 to the 2nd IM space.

Corticosteroid injections administered prior to surgery for 25 cases (93%).

• Three cases underwent a series of preoperative sclerosing injections.

• Of the 22 (81%) procedures with patient satisfaction information, 11 (50%) had an excellent result, 2 (9%) a good result, none a fair result, and 9 (41%) a poor outcome. Among patients with poor satisfaction (n=9), 5 required an open neurectomy and 2 required additional corticosteroid injections. For the 5 cases with missing patient satisfaction information, none progressed to an open neurectomy.

The mean duration between MIND and open neurectomy was 16.6 ± 12.3 (range 8.9 to 17.5) months.

Preoperatively, the presence of a Mulder's click was noted in 19 (70.4%) IM spaces; absent in 6 (22.2%) and not documented in 2 (7.4%). Among the 6 without a Mulder's click, 5 had an excellent level of satisfaction and 1 was

Discussion & Conclusion

• Findings from this retrospective review of MIND procedures for primary operative management of MN suggests the procedure may not be as efficacious as seen previously in the literature.

• Even with lower rates of success, only a small number of patients required an open neurectomy.

• The best indication to perform a MIND procedure may be among patients that present with an absence of a Mulder's click, a neuroma of smaller size (< 1cm), and/or those with a shorter duration of symptoms.

References

Latinovic R, Gulliford MC, Hughes RA. Incidence of common compressive neuropathies in primary care. J Neurol Neurosurg Psychiatry. 2006;77(2):263–265.

2. Jain S, Mannan K. The diagnosis and management of Morton's neuroma: a literature review. Foot Ankle Spec. 2013;6:307-

3. Valisena S, Petri GJ, Ferrero A. Treatment of Morton's neuroma: A systematic review. Foot Ankle Surg. 2017;pii:S1268-

4. Bradley N, Miller WA, Evans JP. Neuroma: analysis of results following surgical excision in 145 patients. South Med J.

6. Gauthier G. Thomas Morton's Disease. Clinical Orthopaedics and Related Research. 1979;142:90–2.

Barrett SL, Rabat E, Buitrago M, Rascon V, Applegate PD. Endocsopic Decompression of Intermetatarsal Nerve (EDIN) for the Treatment of Morton's Entrapment- Multicenter Retrospective Review. Open Journal of Orthopedics. 2012;02:19-24. 8. Dellon AL. Treatment of Mortons neuroma as a nerve compression. The role for neurolysis. Journal of the American Podiatric Medical Association. 1992;82(8):399-402

9. Okafor B, Shergill G, Angel J. Treatment of Morton's neuroma by neurolysis. Foot Ankle Int. 1997;18:284-287.

10. Park EH, Kim YS, Lee HJ, Koh YG. Metatarsal Shortening Osteotomy for Decompression of Morton's Neuroma. Foot & Ankle International. 2013;34(12):1654-60.

11. Shapiro SL. Endoscopic decompression of the inter-metatarsal nerve for Morton's neuroma. Foot Ankle Clin. 2004;9: 397-407. 12. Zelent ME, Kane RM, Neese DJ, Lockner WB. Minimally Invasive Mortons Intermetatarsal Neuroma Decompression. Foot & Ankle International. 2007;28(2):263-5

Barrett SL, Walsh AS. Endoscopic Decompression of Intermetatarsal Nerve Entrapment. Journal of the American Podiatric Medical Association. 2006;96(1):19–23.